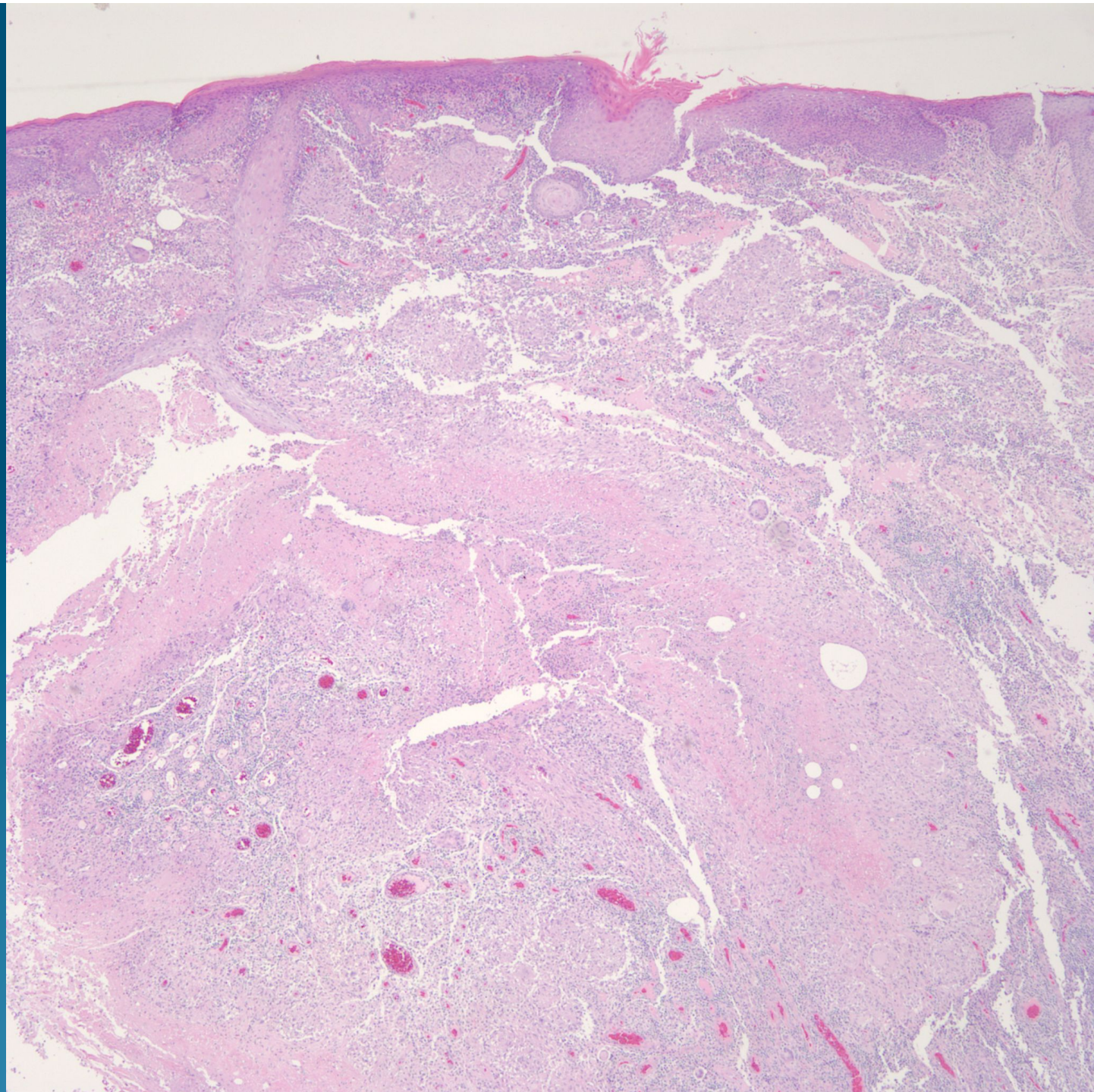
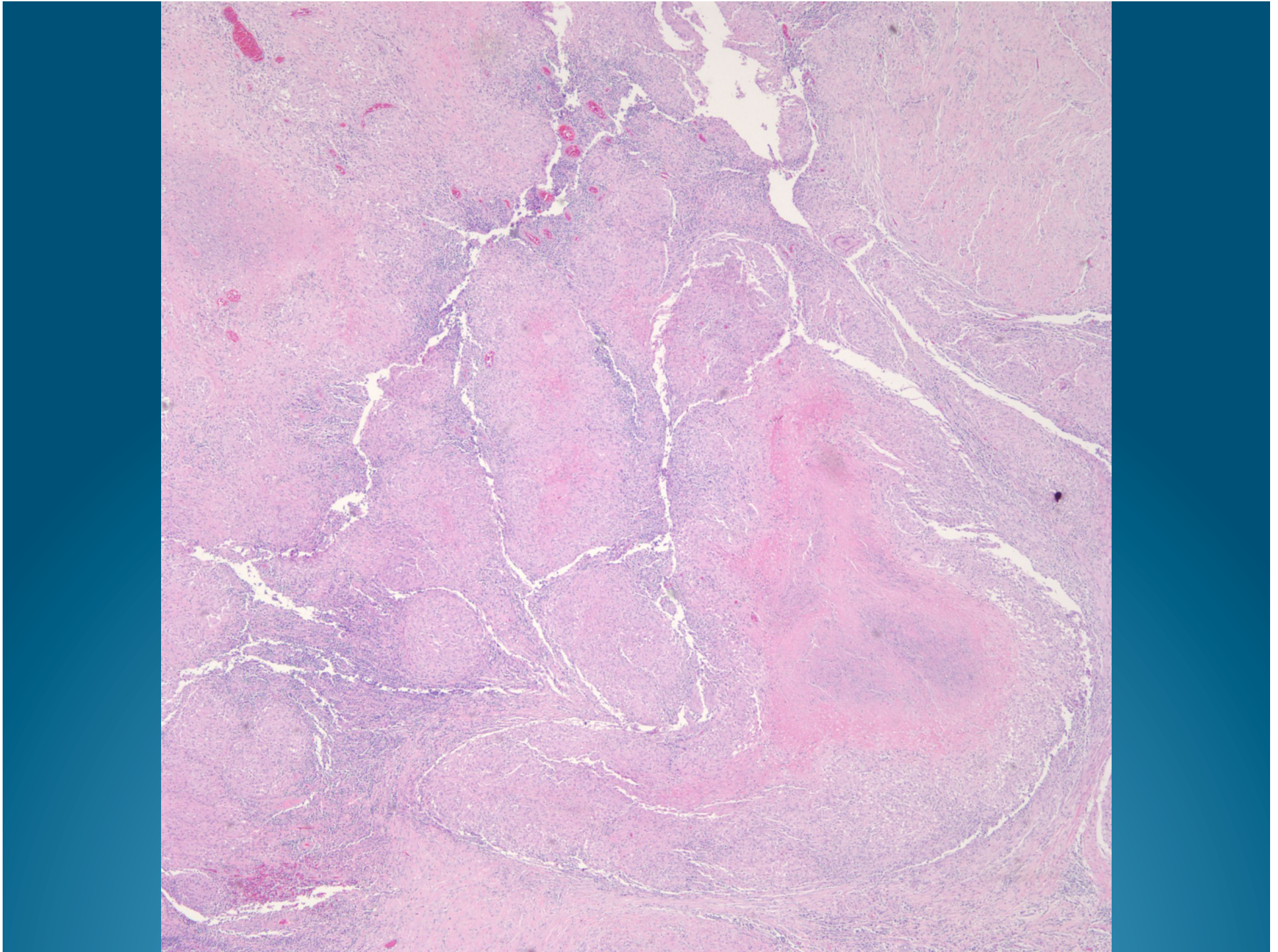
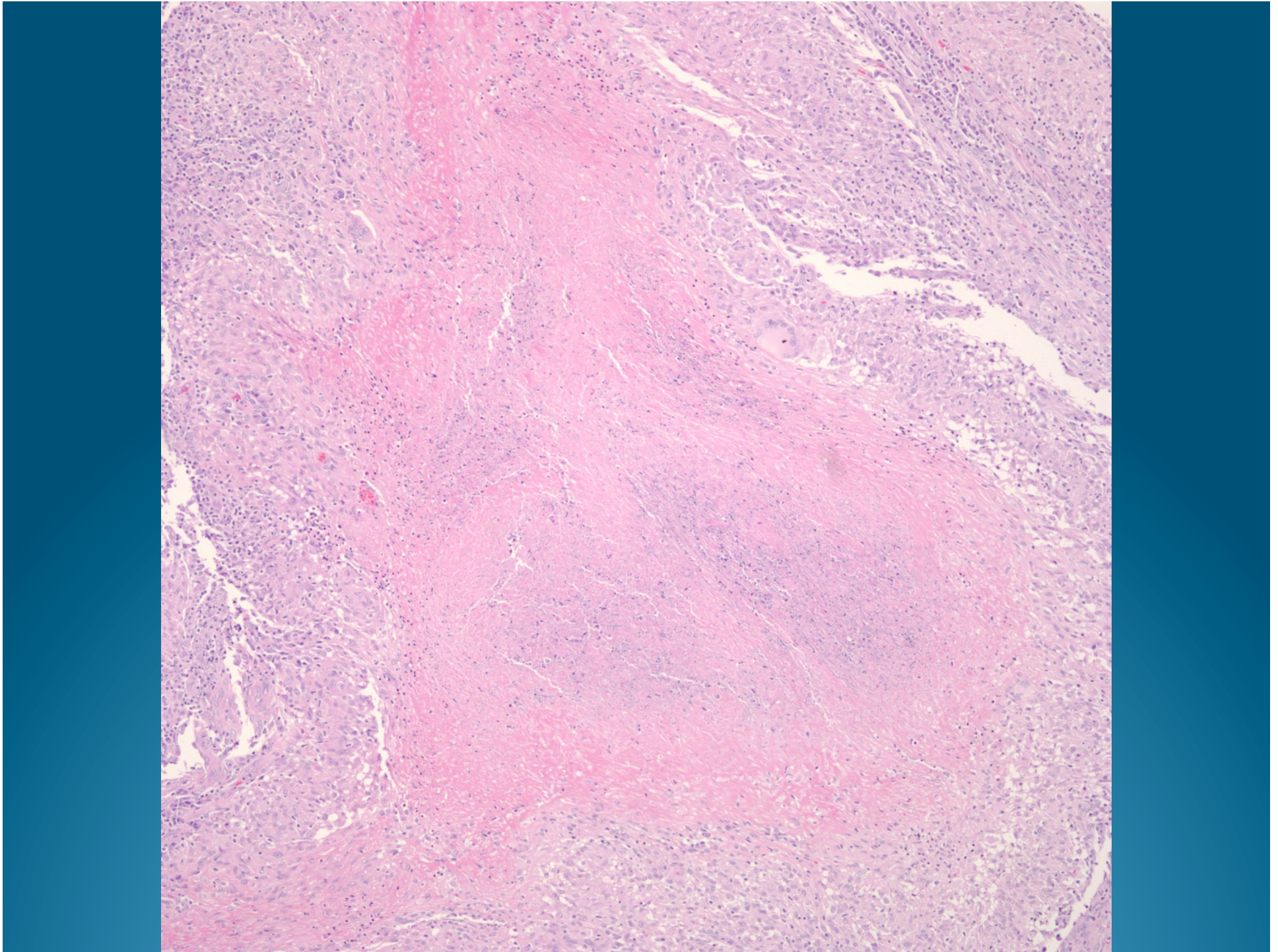
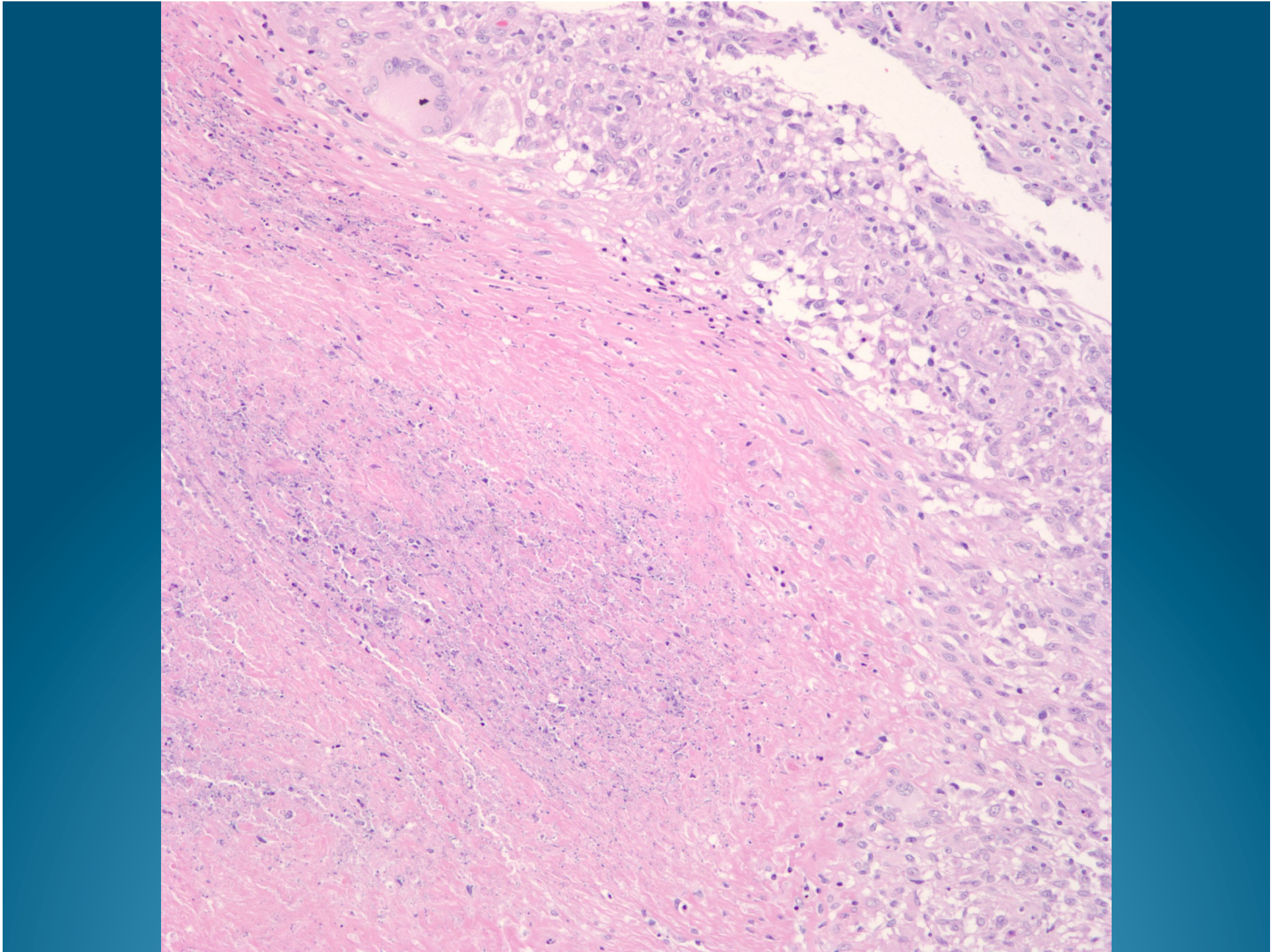
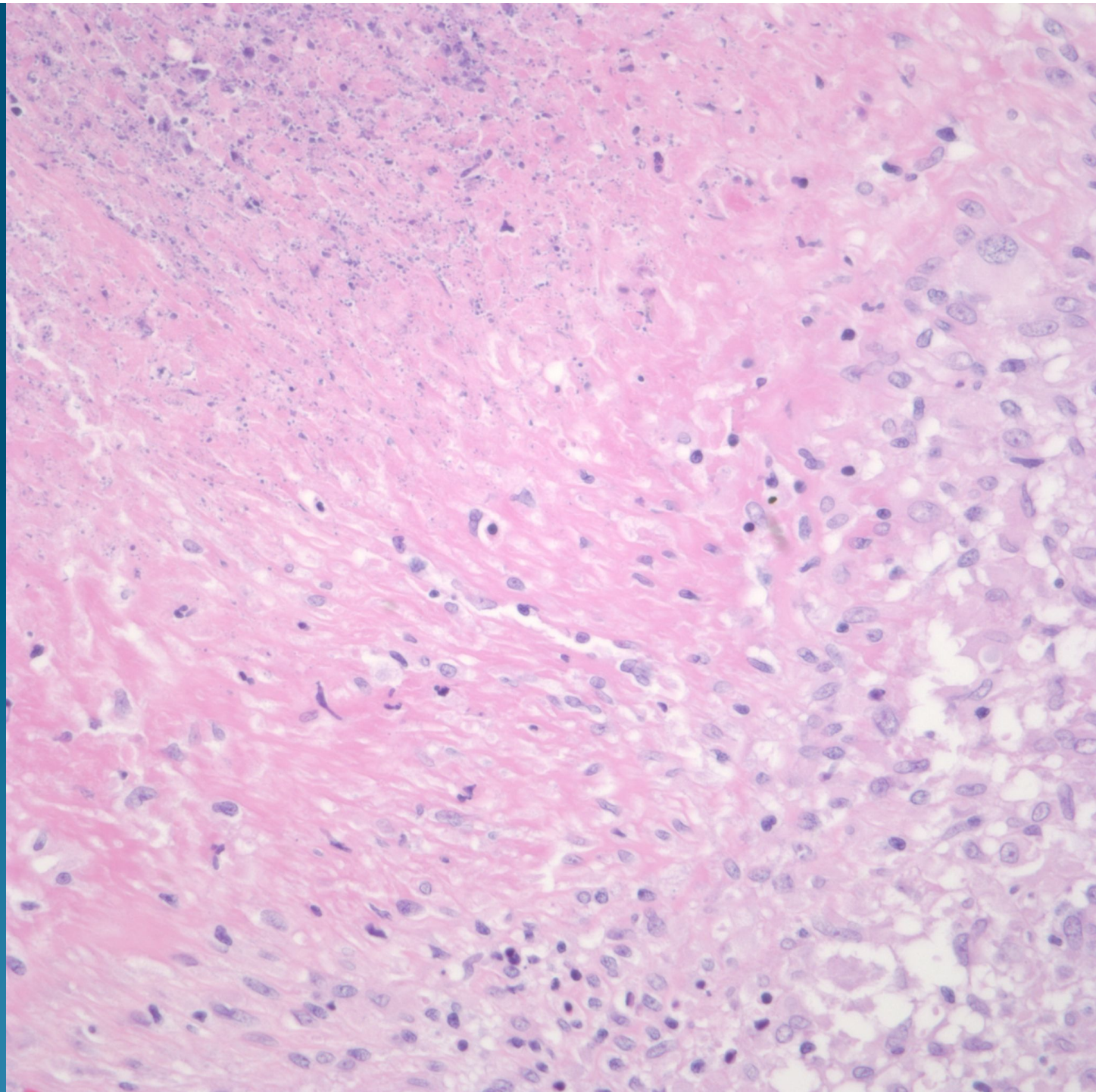




Suppurative Necrotizing
Granuloma, Probably Infectious



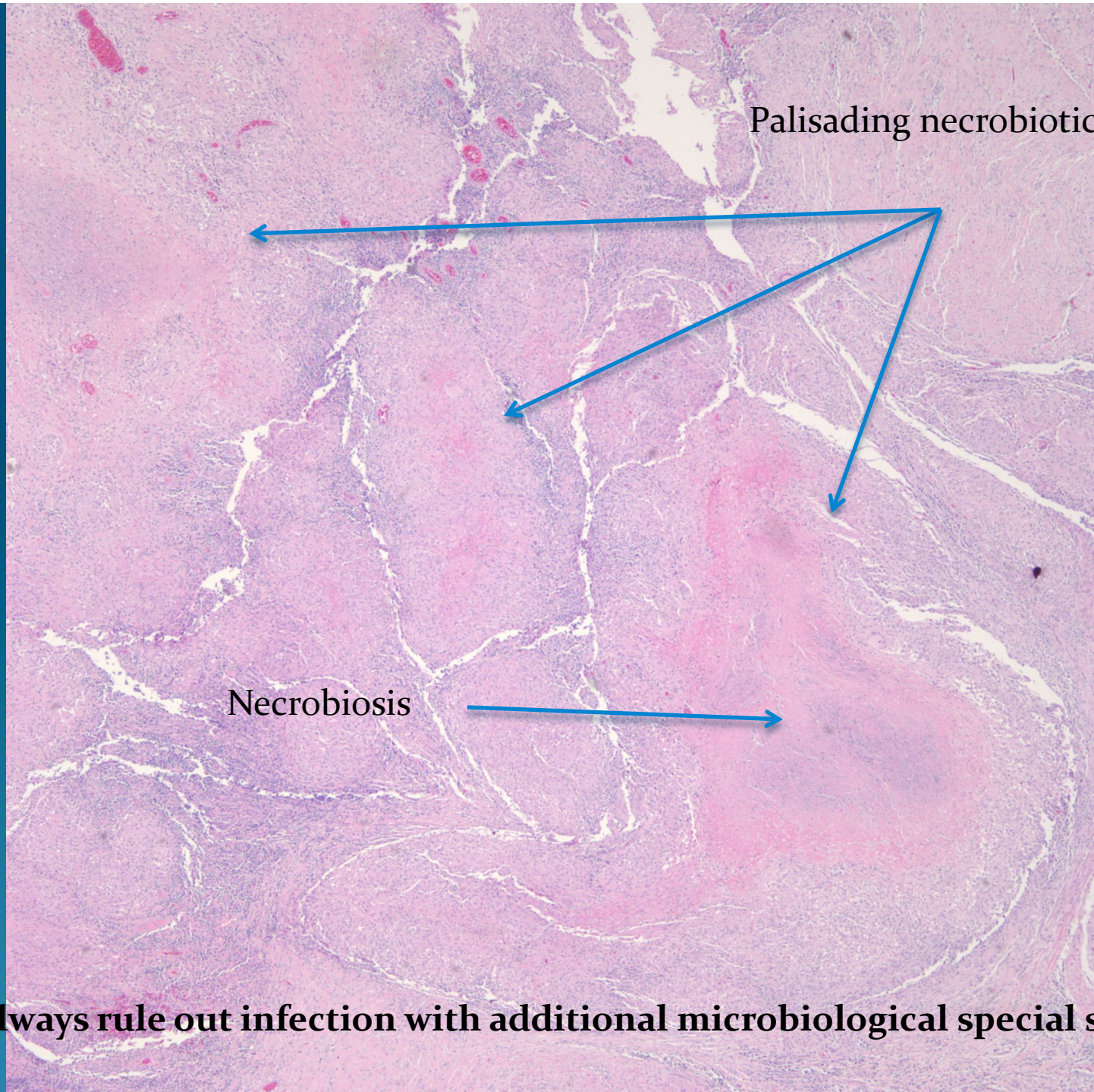

Palisading necrobiotic granuloma

Necrobiosis

Always rule out infection with additional microbiological special stains